

# Sonographic features and ultrasonography-guided fine-needle aspiration of metastases to the thyroid gland

Jung Hyun Yoon, Eun-Kyung Kim, Jin Young Kwak, Hee Jung Moon, Ga Ram Kim

Department of Radiology, Research Institute of Radiological Science, Yonsei University College of Medicine, Seoul, Korea

**Purpose:** To evaluate the characteristic ultrasonographic (US) features of metastatic carcinoma to the thyroid, and how accurate US features and ultrasonography-guided fine-needle aspiration (US-FNA) are for the diagnosis of thyroid metastases.

**Methods:** Twenty-three thyroid lesions in 23 patients (mean age, 66.7 years; range, 46 to 85 years) that had been diagnosed as thyroid metastases were included. The composition, echogenicity, margin, shape, presence of calcifications, underlying parenchymal echotexture, and vascularity were analyzed in US images of the thyroid metastases. Final US assessments were categorized into probably benign and suspicious malignancy. The presence of suspicious metastatic cervical lymph nodes was noted. The medical records, US-FNA cytology, and pathology reports of these patients were retrospectively reviewed.

**Results:** Of the 23 thyroid lesions, the general US appearance was mass-forming in 21 (91.3%) and non-mass-forming in 2 (8.7%). All 23 lesions showed a solid tumor composition. Common US features among the 21 mass-forming thyroid metastases were hypoechogenicity (81.0%), non-circumscribed margins (90.5%), no calcifications (76.2%), and parallel shape (81.0%). Suspicious cervical lymph nodes were present in 18 patients (78.3%). Of the 23 lesions, 21 (91.3%) were classified as suspicious malignancy, and 2 (8.7%) as probably benign. US-FNA showed diagnostic results specific for metastases in 21 of the 22 patients (95.5%) who had undergone US-FNA.

**Conclusion:** Common US features in thyroid metastasis were hypoechogenicity, non-circumscribed margins, no calcifications, parallel shape, and the presence of suspicious cervical lymph nodes. US-FNA can be effectively used in the diagnosis of thyroid metastasis, preventing unnecessary surgery.

**Keywords:** Thyroid gland; Ultrasonography; Neoplasm metastasis; Biopsy, fine needle

## Introduction

With the exponential development of diagnostic and therapeutic technology, the overall survival

# ULTRA SONO GRAPHY

## ORIGINAL ARTICLE

<http://dx.doi.org/10.14366/usg.13014>  
pISSN: 2288-5919 • eISSN: 2288-5943  
Ultrasonography 2014;33:40–48

Received: October 8, 2013  
Revised: October 16, 2013  
Accepted: November 26, 2013

**Correspondence to:**  
Eun-Kyung Kim, MD, Department of Radiology, Research Institute of Radiological Science, Yonsei University College of Medicine, 50 Yonsei-ro Seodaemun-gu, Seoul 120-752, Korea  
Tel. +82-2-2228-7400  
Fax. +82-2-393-3035  
E-mail: [ekkim@yuhs.ac](mailto:ekkim@yuhs.ac)

This is an Open Access article distributed under the terms of the Creative Commons Attribution Non-Commercial License (<http://creativecommons.org/licenses/by-nc/3.0/>) which permits unrestricted non-commercial use, distribution, and reproduction in any medium, provided the original work is properly cited.

Copyright © 2014 Korean Society of Ultrasound in Medicine (KSUM)



**How to cite this article:**  
Yoon JH, Kim EK, Kwak JY, Moon HJ, Kim GR. Sonographic features and ultrasonography-guided fine-needle aspiration of metastases to the thyroid gland. Ultrasonography. 2014 Jan;33(1):40-48.

of patients who have been diagnosed with a specific neoplasm has increased. Along with prolonged patient survival, detection of secondary involvement of the malignant neoplasm in other organs, that is, distant metastases, has also increased [1,2]. Detection and diagnosis of distant metastases has critical significance, since this directly affects the prognosis and treatment planning.

Theoretically, distant metastasis can involve any organ of the body, including the thyroid gland. Metastasis to the thyroid gland is rarely observed in clinical practice, but overall incidences have been reported to range from 1.9% to 24% in various autopsy series [3–5], with metastasis from the kidney, breast, and lungs most frequently reported [4,6,7]. Asymptomatic thyroid nodules are nowadays commonly found due to widespread ultrasonography (US) examinations, and when considering the clinical significance of metastatic carcinoma to the thyroid in cancer patients, differential diagnosis between primary thyroid disease and metastatic ones is essential. US is a safe, easy, and accurate imaging modality that shows excellent performance when used in imaging of the thyroid and adjacent neck areas, and it enables US-guided fine-needle aspiration (US-FNA), which is considered the gold standard in the preoperative diagnosis of various thyroid lesions [8–10]. Although reported in fragments in studies on the clinical characteristics and prognosis of thyroid metastases [3,4,11,12], to our knowledge only a few studies have reported in general on the US features of metastatic carcinoma of the thyroid [13–15]. The purpose of this study was to evaluate the characteristic US features of metastatic carcinoma of the thyroid, and how accurate these imaging features and cytology results obtained from US-FNA are in the diagnosis of metastases to the thyroid gland.

## Materials and Methods

### Patients

This retrospective study was approved by our Institutional Review Board (IRB) and neither patient approval nor informed consent was required for the review of medical records or US images. Informed consent was signed and obtained from all patients prior to US-FNA or surgery.

From January 2003 to December 2009, we searched the medical records database of our institution for the diagnosis of 'thyroid metastases.' During this period, 27 patients were diagnosed with metastatic lesions to the thyroid gland by US-FNA, US-guided core needle biopsy (US-CNB) or surgery. Among them, 3 were excluded for the following reasons: metastasis originating from direct invasion of the primary mass located near the thyroid such as the thymus and esophagus (n=2) or failure to obtain US images (n=1). One case that had been published in a previous report was also excluded

[16]. A total of 23 thyroid nodules in 23 patients were included in this study. The medical records, US images and radiological reports, and cytopathologic reports of these patients were retrospectively reviewed.

### US Imaging and US-FNA Procedures

US was performed in all patients using a 7- to 15-MHz linear array transducer (HDI 3000 or 5000; Philips Medical Systems, Bothell, WA, USA) or a 5- to 12-MHz linear array transducer (iU22; Philips Medical Systems). Compound imaging was obtained in all images using HDI5000 or iU22 machines.

Real-time US was performed by 1 of 5 board-certified radiologists with 1–15 years of experience in thyroid imaging. To reduce the interobserver variability of the US features of the thyroid masses, the US images were retrospectively reviewed by 1 radiologist (JHY) with 4 years of experience in thyroid imaging. This radiologist was informed of the presence of metastatic carcinoma to the thyroid in the patients during image review. The general US appearance of the lesions diagnosed as thyroid metastasis was categorized as follows: mass-forming, for lesions that showed obvious borders between the metastatic lesion and surrounding thyroid parenchyma, and non-mass-forming, for lesions that did not show clear-cut borders between the metastatic lesion and thyroid parenchyma.

The US features of the mass-forming metastatic lesions were classified into the following categories: internal component (solid, mixed solid and cystic, or cystic), echogenicity (hyper- or isoechoic, hypoechoic compared to the thyroid parenchyma, or markedly hypoechoic compared to the strap muscle), margin (circumscribed, microlobulated, or irregular), presence of calcifications, and shape (parallel, defined as being greater in its transverse dimension than the anteroposterior dimension; or non-parallel, defined as being greater in its anteroposterior dimension than the transverse dimension) [17]. Malignant US features were defined as marked hypoechoic, non-circumscribed margins, presence of calcifications, and non-parallel shape, based on previously published criteria [17]. Final assessments of the thyroid nodules were given as 'probably benign' when none of the suspicious US features described above were present or 'suspicious malignancy' when 1 or more suspicious US features described above were present. Vascularity measured on power Doppler US was available in 16 patients, and was categorized into no, peripheral, or intranodular vascularity [18].

The extent of the metastatic lesion to the thyroid was classified into one of three categories: single; multifocal, defined as multiple lesions showing similar US features to the biopsy-proven index mass involving one thyroid lobe; or bilateral, defined as multiple suspicious masses similar to the index mass involving both thyroid

lobes [5]. The cervical areas were thoroughly evaluated during US for the presence of metastatic lymph nodes, and lymph nodes showing 1 or more of the following US features were considered suspicious: loss of fatty hilum, cystic change, round shape (long/transverse diameter ratio <1.5), or mixed and peripheral vascular pattern on power Doppler [19,20].

**US-FNA and Cytological Analyses**

US-FNA or US-CNB was subsequently performed by the same radiologist who obtained the real-time US images. In cases of patients with multiple lesions, US-FNA or biopsy was performed targeting the lesion with the most suspicious US feature, or at the largest mass when multiple lesions showed similar US features. US-FNA was performed with a range of 2 to 4 passes from the targeted thyroid nodule using a 23-gauge needle attached to a 20-mL

disposable syringe with an aspirator or a 23-gauge needle attached to a 2-mL disposable syringe without an aspirator, depending on the radiologist’s preference. US-CNB was performed in 3 patients for more confirmative pathology results after ambiguous cytology results (n=1), and for additional immunohistochemistry staining for differential diagnosis after being diagnosed with metastasis on cytology (n=2). Using an 18-gauge automated core biopsy needle and a spring-loaded biopsy gun (Promac 2.2L; Manan Medical Products, Northbrook, IL, USA), two cores were routinely obtained from each patient. Local anesthesia was not routinely applied during US-FNA but was used during US-CNB. Aspirated material from US-FNA was expelled onto glass slides, smeared, and immediately placed in 95% alcohol for Papanicolaou staining. The remaining material in the syringe was rinsed in normal saline for cell block processing.

**Table 1.** Clinicopathologic features of the 23 patients with thyroid metastases

No.	Gender/age	Primary cancer site	Detection	Primary tumor diagnosis to thyroid metastases (mo)	Metastasis to other sites	Treatment	Survival (mo)	Diagnostic method	Surgery
1	M/66	Lung	PE	Synchronous	–	Chemotherapy	13	US-FNA	–
2	F/52	Breast	PE	24	Bone	–	2	US-FNA	–
3	M/77	Oropharynx	PET	121	Lung	Chemotherapy	8	US-FNA	Right lobectomy
4	F/70	Colon	PET	Synchronous	Liver, lung, bone	–	3	US-FNA	–
5	F/51	Breast	US	134	Liver, bone	Chemotherapy	4	US-FNA	–
6	M/78	Glottis	PET	Synchronous	–	Chemotherapy	38	US-FNA	–
7	F/72	Lung	PE	119	–	Chemotherapy	46, Alive	US-FNA	–
8	F/76	Lung	PE	Synchronous	Bone	Chemotherapy	31	US-FNA	–
9	F/51	Uterine cervix	PE	11	Lung, brain	Chemotherapy	2	US-FNA, US-CNB	–
10	F/78	Lung	PET	6	Lung	Chemotherapy	7	US-FNA	–
11	M/46	Stomach	PE	16	Liver	Chemotherapy	19	US-FNA	–
12	M/67	Colon	PET	93	Lung	Chemotherapy	12	US-FNA	Total thyroidectomy
13	F/50	Breast	PET	24	Lung	Chemotherapy	5	US-FNA	–
14	F/62	Lung	PET	Synchronous	–	Chemotherapy	60, Aalive	US-FNA	–
15	M/59	Primary unknown	PE	Synchronous	Liver	–	2	US-FNA, US-CNB	–
16	F/81	Primary unknown	PET	Synchronous	Lung	Chemotherapy	3	US-FNA	–
17	M/67	Lung	CT	Synchronous	Liver	–	2	US-FNA	–
18	M/78	Kidney	PET	192	Lung	Chemotherapy	29	US-FNA, US-CNB	–
19	M/85	Colon	PE	23	–	Chemotherapy	2	US-CNB	–
20	M/73	Lung	PET	11	–	–	3	US-FNA	–
21	M/76	Lung	PET	43	–	–	3	US-FNA	–
22	M/61	Gallbladder	CT	Synchronous	Bone	–	6	US-FNA	–
23	M/57	Lung	CT	Synchronous	–	–	6	US-FNA	–

PE, physical examination; PET, 18F-fluorodeoxyglucose (FDG) positron emission tomography; CT, computed tomography; US-FNA, ultrasonography-guided fine needle aspiration; US-CNB, ultrasonography-guided core needle biopsy.

One of 5 cytopathologists specializing in thyroid pathology interpreted the slides or specimen obtained from US-FNA or US-CNB, respectively. The cytopathologists were not present during biopsy procedures, and additional staining was performed on a case-by-case basis at the suggestion of the cytopathologist.

## Results

### Clinical Features of the Patients

The clinical features of the 23 patients are summarized in Table 1. Of the 23 patients included in this study, 13 (56.5%) were men and 10 (43.5%) were women. The mean age of the patients at the time of diagnosis of thyroid metastasis was 66.7 years (range, 46 to 85 years). Metastatic lesions to the thyroid were detected by the presence of symptoms or abnormal features during physical examination (n=8), or incidentally by various imaging modalities such as US, computed tomography (CT), or positron emission tomography (PET; n=15).

The locations of the primary tumor in the 23 patients with thyroid metastasis were as follows: lung (n=9), colon (n=3), breast (n=3), head and neck (n=2), uterine cervix (n=1), stomach (n=1), gallbladder (n=1), kidney (n=1), and primary unknown (n=2). Fourteen patients (60.9%) had metastatic lesions in organs other than the thyroid, such as the liver, lungs, bone, and brain. Thyroid metastasis was detected during initial diagnosis and routine work-up for cancer staging of the primary tumor in 10 patients. The mean interval between the primary tumor diagnosis and thyroid metastasis of the remaining 13 patients was 62.8 months, ranging from 6 to 192 months.

Two of the patients had lobectomy performed simultaneously to the operation on the primary tumor, of which both were confirmed to have metastatic thyroid carcinoma by surgical pathology. Fifteen patients were treated with chemotherapy, while the remaining 8 patients were referred to hospice care. Twenty-one patients have expired and 2 are alive to the present date, having survived for 46 and 60 months, respectively. The mean survival time of the



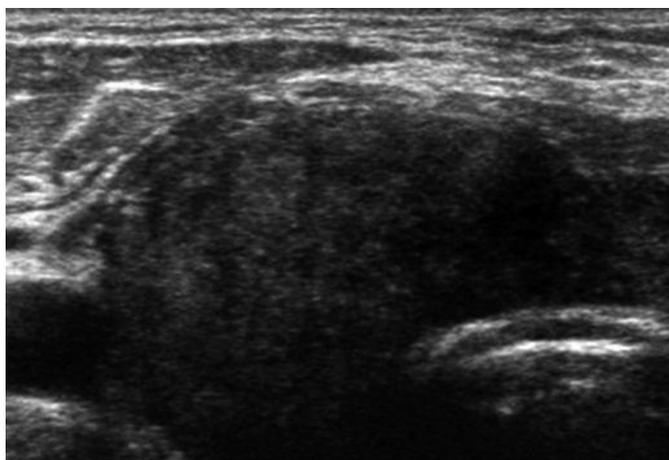

A



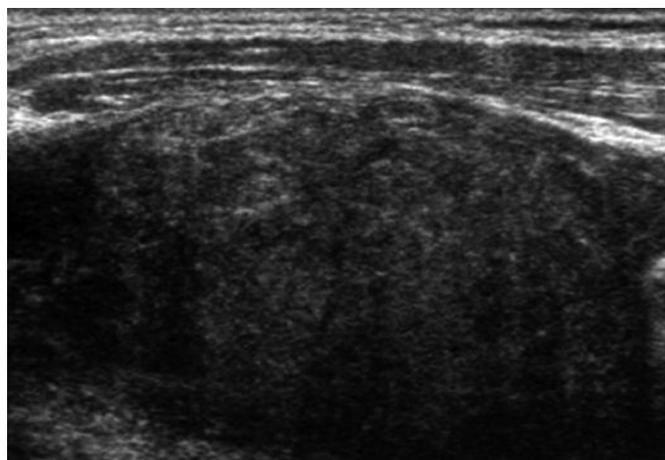

B



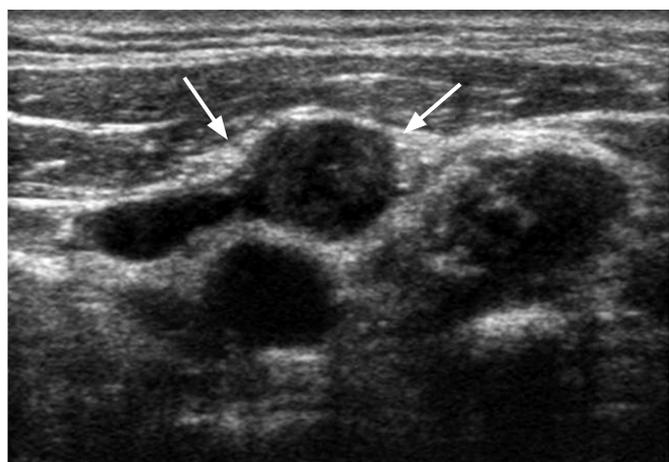

C

**Fig. 1.** An 85-year-old man with colon cancer.

This patient complained of a palpable neck mass 23 months after an initial diagnosis with colon cancer. Ultrasonography (US) images (A, right transverse; B, left transverse) of the thyroid show diffuse enlargement with a heterogeneous appearance of the thyroid parenchyma. Several suspicious cervical lymph nodes (arrows) are noted on US (C). Final US assessment of this lesion was suspicious malignancy. US-guided fine-needle aspiration was performed from the right thyroid, revealing metastasis from colon cancer. Disseminated lung metastasis was also detected during the diagnostic work-up. The patient underwent systemic chemotherapy and died 2 months after detection of the thyroid metastasis.

21 patients was 9.5 months, ranging from 2 to 38 months. The two patients who are alive have been treated with chemotherapy without surgery.

**US Features and US-FNA of Thyroid Metastases**

The mean size of the metastatic lesions to the thyroid measured on US was 27.2 mm (range, 5 to 58 mm). The US appearance of the 23 thyroid lesions were mass-forming in 21 (91.3%) and non-mass-forming in 2 (8.7%) (Fig. 1). Seventeen of the metastatic lesions (73.9%) presented as single lesions, while the remaining 6 (26.1%) showed bilaterality.

The US features of the 21 mass-forming metastatic lesions are summarized in Table 2. All 21 lesions showed solid tumor composition. Common US features among all 21 thyroid metastases

were hypoechogenicity (81.0%); non-circumscribed margins, that is, microlobulated or irregular margins (90.5%); no calcifications (76.2%); and parallel shape (81.0%) (Fig. 2). Of the 14 nodules in which vascularity was available, 12 (85.7%) showed peripheral vascularity on power Doppler US. Regardless of the general US appearance of the 23 thyroid lesions, 21 (91.3%) were classified as suspicious malignancy,, and 2 (8.7%) as probably benign (Fig. 3). Suspicious cervical lymph nodes were present in 18 patients (78.3%) (Figs. 1C, 2C). Three of the 21 suspicious malignant masses had more than 2 suspicious US features, among which hypoechogenicity, irregular margins, and the presence of suspicious cervical lymph nodes were present in all 3 cases. Of the 2 masses that were probably benign, 1 had suspicious cervical lymph nodes, while the other did not show abnormal cervical lymph nodes on US examinations. In the latter case, the thyroid nodule showed intense FDG uptake on PET scans which prompted us to perform US-FNA in spite of rather benign US features.

Of the 23 lesions, 22 had US-FNA performed and 4 had US-CNB done with or without US-FNA. Among the 22 lesions with US-FNA, 21 (95.5%) had diagnostic results specifically suggesting metastasis to the thyroid, and 1 (4.5%) was non-diagnostic. Two had US-CNB performed simultaneously with US-FNA according to the clinician’s request for special staining results needed in deciding upon a chemotherapy regimen, and 1 was performed after non-diagnostic cytology for confirmative results.

**Discussion**

Clinically evident thyroid metastases are considered rather rare, mostly detected only on autopsy [15,21–24]. Technically, all sorts of primary tumors can metastasize to the thyroid, but tumors from the kidney, breast, and lungs were the most frequently reported sites, with clear cell renal cell carcinoma consisting of more than 50% of all thyroid metastases [4,6,25–28]. In our study though, the most common primary tumor site was the lung (37.5%, 9 of 24), followed by the colon and breast. Only 1 patient (4.2%) with renal cell carcinoma had metastasis in the thyroid gland, which is in conflict with many reports. This may have been due to the differences in cancer prevalence among study populations; newly developed malignancies involving the kidney comprise only 2.5% of all cancers, while cancers of the lung, gastrointestinal tract, and breast are leading causes of death in Korea [29].

US features of metastatic carcinoma to the thyroid are known to be nonspecific, appearing as inhomogeneous, hypoechoic, ill-defined, solid lesions with or without metastatic cervical lymphadenopathy [6,11,13,14,26]. The results of our study also revealed similar features; the most common US features in thyroid metastasis were

**Table 2.** US features of the 21 mass-forming thyroid metastatic lesions

Variable	No. of patients (%)
<b>Composition</b>	
Solid	21 (100.0)
Mixed solid and cystic	0 (0.0)
Cystic	0 (0.0)
<b>Echogenicity</b>	
Hyper- or isoechoic	0 (0.0)
Hypoechoic	17 (81.0)
Markedly hypoechoic	4 (19.0)
<b>Margin</b>	
Circumscribed	2 (9.5)
Microlobulated	17 (81.0)
Irregular	2 (9.5)
<b>Calcifications</b>	
Absent	16 (76.2)
Present	5 (23.8)
<b>Shape</b>	
Parallel	17 (81.0)
Non-parallel	4 (19.0)
<b>Vascularity</b>	
Peripheral	12 (85.7)
Mixed	2 (14.3)
Not available	7 (–)
<b>Abnormal cervical lymph nodes</b>	
Absent	3 (14.3)
Present	18 (85.7)
<b>Final assessment</b>	
Probably benign	2 (9.5)
Suspicious malignancy	19 (90.5)

solid composition, hypoechogenicity, non-circumscribed margins, no calcifications, parallel shape, and the presence of suspicious cervical lymph nodes. Most of the lesions included were assessed as suspicious malignancy (91.7%), which may lead to recommending US-FNA for diagnosis, but without acknowledgement of the patient's cancer history, metastatic carcinoma of the thyroid may not be included in the differential diagnosis based on US features alone. Specifically, 17 of the metastatic lesions (73.9%) did not contain microcalcifications, a typical finding representing psammoma bodies in primary thyroid malignancy [30,31]. This, along with other suspicious US features, may lead to suspicion of metastasis in patients with a known primary tumor, as suggested in another study [14]. In addition, 78.3% of the patients included had suspicious cervical lymph nodes present on US examinations. Whereas US features of thyroid metastases prove to be rather nonspecific, the presence of suspicious lymph nodes in a patient who has been

diagnosed or treated for cancer may raise suspicion of metastasis in thyroid masses revealed on the same US examination, especially among those showing no suspicious US features. For example, 1 of the 2 cases in our study showing US features that were probably benign had cervical lymph nodes suspicious for metastasis on US (Figs. 1, 2).

Several studies have suggested the preference of metastases to the thyroid in multinodular goiter or pre-existing thyroid nodules [16, 26,29,32]. Metastasis to the thyroid is rather rare considering the vast blood volume passing through it, which can be explained by (1) the high oxygen and iodine concentration of the thyroid gland and (2) the rapid arterial blood flow passing through the thyroid gland [7,22,33]. It has been hypothesized that metastatic cells may favor thyroid parenchyma with preexisting thyroid abnormalities such as neoplasms, goiter, or thyroiditis, which contains lower concentrations of iodine or oxygen [16,29], but controversy remains. One report



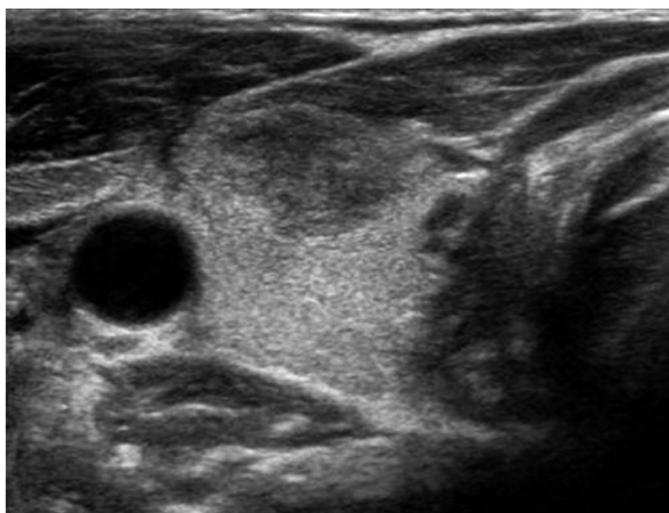

A



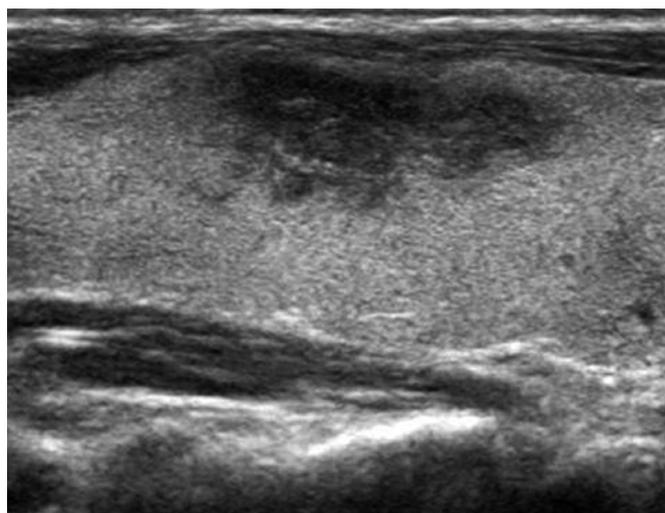

B



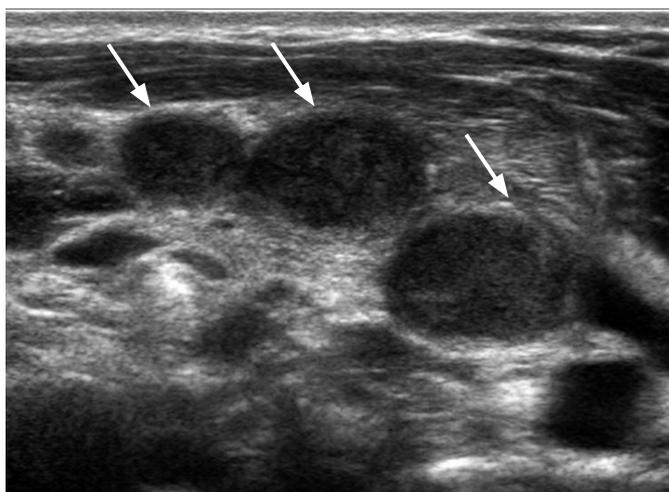

C

**Fig. 2.** A 46-year-old man with stomach cancer.

This patient presented with discomfort to the neck area 16 months after diagnosis with stomach cancer. Ultrasonography (US) was performed (A, transverse; B, longitudinal), revealing a 20-mm hypoechoic mass with irregular margins, parallel orientation, and no calcifications. Multiple suspicious cervical lymph nodes (arrows) can also be noted on the US (C). The final US assessment was suspicious malignancy. US-guided fine-needle aspiration was performed, and the thyroid mass was diagnosed as metastasis. Distant metastasis to the rectum had also been detected on endoscopic examination. The patient underwent systemic chemotherapy and died 19 months later.



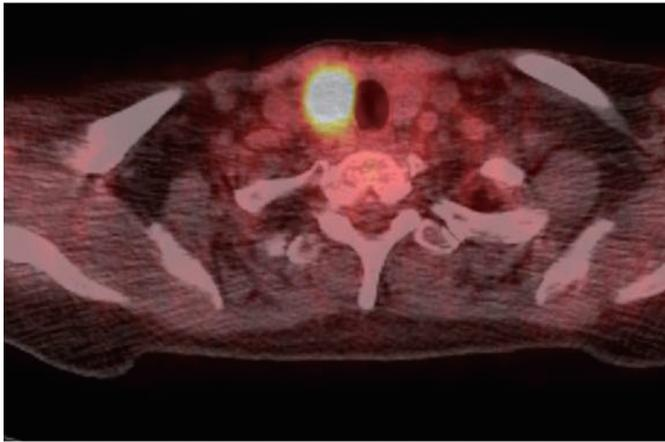

A



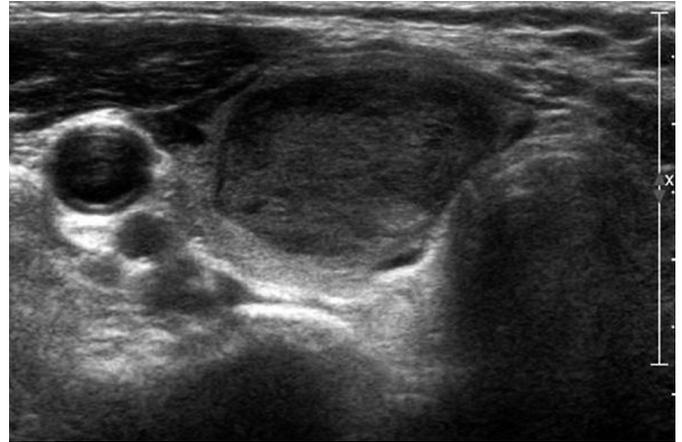

B



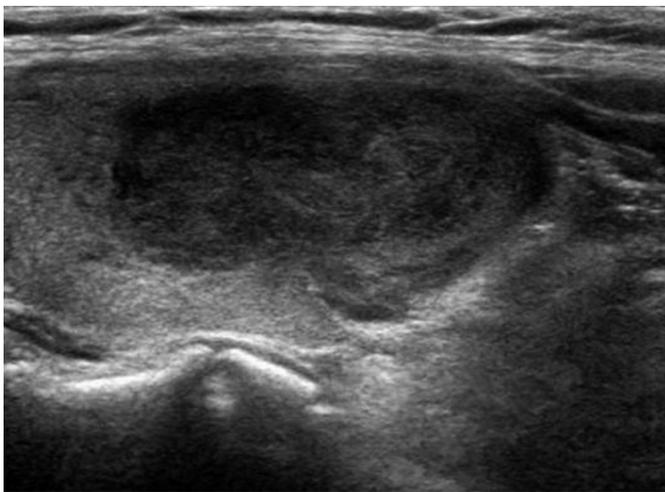

C

**Fig. 3.** A 62-year-old woman with lung cancer.

On the  $^{18}\text{F}$ -fluorodeoxyglucose positron emission tomography-computed tomography scan obtained for lung cancer staging, an incidental thyroid mass with increased fluorodeoxyglucose uptake can be observed in the right thyroid (A). Ultrasonography (US) performed prior to US-guided fine-needle aspiration (US-FNA; B, transverse; C, longitudinal) shows a 24-mm hypoechoic solid mass with well-defined margins, parallel shape, and no calcifications. No suspicious cervical lymph nodes were detected on the US. The final US assessment of this lesion was probably benign. The result of US-FNA cytology was metastatic carcinoma from lung cancer. The patient underwent systemic chemotherapy and is alive to the present date, 60 months after diagnosis of the thyroid metastasis.

showed the development of metastasis within a preexisting thyroid nodule [16], but the detection of newly developed lesions within the thyroid is generally difficult without serial US examinations performed for comparison. Whether metastases to the thyroid glands actually prefer preexisting thyroid nodules was difficult to evaluate in this study because, in all of the 23 patients, the US examination revealing thyroid metastases was the initial examination performed.

Early detection and treatment of metastases in cancer patients critically affect patient outcomes; therefore, differential diagnosis of thyroid lesions showing these US features is essential. When considering the grave prognosis of the patient if the lesion proves to be metastasis, preoperative diagnosis of the thyroid nodule can help avoid unnecessary surgery [4,6]. As in the differential diagnosis of various thyroid nodules besides metastatic carcinoma, US-FNA can be used as a simple, inexpensive, and effective tool in the cytologic diagnosis of metastatic lesions [3,6,12,19,28,32]. Of the 23 patients included in our study, 22 had undergone US-FNA for diagnosis, among which 21 (95.5%) had been specifically diagnosed with

metastasis on cytology. Only 1 patient's cytology turned out to be non-diagnostic, and this patient had thyroid metastasis confirmed by US-CNB. On cytologic evaluation, most cytology specimens from metastatic carcinoma to the thyroid show abundant cellularity with cells typical of the original cancer site [34]. However, even then, without being informed of the possibility of metastasis, diagnosis of metastatic lesions to the thyroid can be rather confusing since the cytology features of metastatic high-grade malignancy are similar to rare primary thyroid malignancies such as anaplastic or clear cell thyroid carcinoma [3,4,6,35]. Additional immunohistochemical stains may also aid the diagnosis of metastasis, showing negative results for thyroglobulin and calcitonin and positive results for cytokeratin subtypes [12,27]. Four patients included in this study had undergone immunohistochemical staining of cytology specimens, all of which showed negative results for thyroglobulin. In spite of the strengths of US-FNA in diagnosis of various thyroid lesions, controversy remains about using US-FNA on nodules suspicious for thyroid metastases, given its high false-negative rates, ranging from 13%

to 28.7% [33]. Surgical resection may be considered on selected patients for both diagnosis and complete resection of the metastatic mass, but whether surgery proves to be beneficial in patients with thyroid metastases has not yet been verified.

There are several limitations to our study. First, only one reviewer retrospectively reviewed the US features of the patients included in this study. The observations of additional reviewers may have produced different study results. Second, only 2 patients had been confirmed to have thyroid metastases based on surgical pathology. Although many studies have proven US-FNA to be accurate in the preoperative diagnosis of thyroid metastases, this method has its limitations in differential diagnosis between primary thyroid cancer such as anaplastic or clear cell variants and thyroid metastases [3,4,6,35].

In the present study, most of the thyroid metastases showed nonspecific US features such as hypoechogenicity, non-circumscribed margins, no calcifications, and parallel shape. Therefore, we recommend that US-FNA be performed when a hypoechoic thyroid nodule without malignant US features is sonographically detected in a patient with clinical suspicion of thyroid metastasis.

ORCID: Jung Hyun Yoon: <http://orcid.org/0000-0002-2100-3513>; Eun-Kyung Kim: <http://orcid.org/0000-0002-3368-5013>; Jin Young Kwak: <http://orcid.org/0000-0002-6212-1495>; Hee Jung Moon: <http://orcid.org/0000-0002-5643-5885>; Ga Ram Kim: <http://orcid.org/0000-0001-6391-5388>

### Conflict of Interest

No potential conflict of interest relevant to this article was reported.

### Acknowledgments

This study was supported in part by the Research Fund of the Korean Society of Ultrasound in Medicine.

## References

- Iguchi T, Matsuoka J, Sato S, Okumura Y, Omori M, Mifune H, et al. F-18 FDG PET demonstration of a thyroid metastasis in a patient with colon cancer. *Clin Nucl Med* 2007;32:361-362.
- Mosci C, McDougall IR, Jeffrey RB, Iagaru A. 18F-FDG PET/CT demonstration of a liver metastasis in a patient with papillary thyroid cancer. *Clin Nucl Med* 2012;37:e234-e236.
- Kim TY, Kim WB, Gong G, Hong SJ, Shong YK. Metastasis to the thyroid diagnosed by fine-needle aspiration biopsy. *Clin Endocrinol (Oxf)* 2005;62:236-241.
- Papi G, Fadda G, Corsello SM, Corrado S, Rossi ED, Radighieri E, et al. Metastases to the thyroid gland: prevalence, clinicopathological aspects and prognosis: a 10-year experience. *Clin Endocrinol (Oxf)* 2007;66:565-571.
- Rizzo M, Rossi RT, Bonaffini O, Scisca C, Sindoni A, Altavilla G, et al. Thyroid metastasis of clear cell renal carcinoma: report of a case. *Diagn Cytopathol* 2009;37:759-762.
- Mirallie E, Rigaud J, Mathonnet M, Gibelin H, Regenet N, Hamy A, et al. Management and prognosis of metastases to the thyroid gland. *J Am Coll Surg* 2005;200:203-207.
- Nakhjavani MK, Gharib H, Goellner JR, van Heerden JA. Metastasis to the thyroid gland: a report of 43 cases. *Cancer* 1997;79:574-578.
- Pinchot SN, Al-Wagih H, Schaefer S, Sippel R, Chen H. Accuracy of fine-needle aspiration biopsy for predicting neoplasm or carcinoma in thyroid nodules 4 cm or larger. *Arch Surg* 2009;144:649-655.
- Tee YY, Lowe AJ, Brand CA, Judson RT. Fine-needle aspiration may miss a third of all malignancy in palpable thyroid nodules: a comprehensive literature review. *Ann Surg* 2007;246:714-720.
- Yoon JH, Moon HJ, Kim EK, Kwak JY. Inadequate cytology in thyroid nodules: should we repeat aspiration or follow-up? *Ann Surg Oncol* 2011;18:1282-1289.
- Eftekhari F, Peuchot M. Thyroid metastases: combined role of ultrasonography and fine needle aspiration biopsy. *J Clin Ultrasound* 1989;17:657-660.
- Wood K, Vini L, Harmer C. Metastases to the thyroid gland: the Royal Marsden experience. *Eur J Surg Oncol* 2004;30:583-588.
- Takashima S, Takayama F, Wang Q, Kobayashi S, Sone S. Thyroid metastasis from rectal carcinoma coexisting with Hashimoto's thyroiditis: gray-scale and power Doppler sonographic findings. *J Clin Ultrasound* 1998;26:361-365.
- Chung SY, Kim EK, Kim JH, Oh KK, Kim DJ, Lee YH, et al. Sonographic findings of metastatic disease to the thyroid. *Yonsei Med J* 2001;42:411-417.
- Ferrozzi F, Bova D, Campodonico F, De Chiara F, Conti GM, Bassi P. US and CT findings of secondary neoplasms of the thyroid--a pictorial essay. *Clin Imaging* 1998;22:157-161.
- Yoon JH, Jeon HM, Kim EK, Kwak JY, Moon HJ. Metastatic colon carcinoma in a preexisting thyroid nodule. *Thyroid* 2010;20:1319.
- Kim EK, Park CS, Chung WY, Oh KK, Kim DI, Lee JT, et al. New sonographic criteria for recommending fine-needle aspiration biopsy of nonpalpable solid nodules of the thyroid. *AJR Am J Roentgenol* 2002;178:687-691.
- Moon HJ, Kwak JY, Kim MJ, Son EJ, Kim EK. Can vascularity at power Doppler US help predict thyroid malignancy? *Radiology* 2010;255:260-269.
- Yoon JH, Kim JY, Moon HJ, Youk JH, Son EJ, Kim EK, et al. Contribution of computed tomography to ultrasound in predicting lateral lymph node metastasis in patients with papillary thyroid carcinoma. *Ann Surg Oncol* 2011;18:1734-1741.
- Imani Moghaddam M, Davachi B, Mostaan LV, Langaroodi AJ, Memar B, Azimi SA, et al. Evaluation of the sonographic features of metastatic cervical lymph nodes in patients with head and neck

- malignancy. *J Craniofac Surg* 2011;22:2179-2184.
21. Shimaoka K, Sokal JE, Pickren JW. Metastatic neoplasms in the thyroid gland: pathological and clinical findings. *Cancer* 1962;15:557-565.
  22. Wychulis AR, Beahrs OH, Woolner LB. Metastasis of carcinoma to the thyroid gland. *Ann Surg* 1964;160:169-177.
  23. Mortensen J, Woolner LB, Bennett WA. Secondary malignant tumors of the thyroid gland. *Cancer* 1956;9:306-309.
  24. Silverman S, Vidone RA. Metastatic tumors in the thyroid. *Pac Med Surg* 1966;74:175-180.
  25. Lester JW Jr, Carter MP, Berens SV, Long RF, Caplan GE. Colon carcinoma metastatic to the thyroid gland. *Clin Nucl Med* 1986;11:634-635.
  26. Fujita T, Ogasawara Y, Doihara H, Shimizu N. Rectal adenocarcinoma metastatic to the thyroid gland. *Int J Clin Oncol* 2004;9:515-519.
  27. Phillips JS, Lishman S, Jani P. Colonic carcinoma metastasis to the thyroid: a case of skip metastasis. *J Laryngol Otol* 2005;119:834-836.
  28. Chen H, Nicol TL, Udelsman R. Clinically significant, isolated metastatic disease to the thyroid gland. *World J Surg* 1999;23:177-180.
  29. Jung KW, Park S, Won YJ, Kong HJ, Lee JY, Seo HG, et al. Prediction of cancer incidence and mortality in Korea, 2012. *Cancer Res Treat* 2012;44:25-31.
  30. Khoo ML, Asa SL, Witterick IJ, Freeman JL. Thyroid calcification and its association with thyroid carcinoma. *Head Neck* 2002;24:651-655.
  31. Robinson PC, Rifkin MD, Price A. Papillary carcinoma of the thyroid gland in a young child. *Ultrasound Q* 2004;20:101-103.
  32. Smith SA, Gharib H, Goellner JR. Fine-needle aspiration. Usefulness for diagnosis and management of metastatic carcinoma to the thyroid. *Arch Intern Med* 1987;147:311-312.
  33. Chung AY, Tran TB, Brumund KT, Weisman RA, Bouvet M. Metastases to the thyroid: a review of the literature from the last decade. *Thyroid* 2012;22:258-268.
  34. Rosai J, Kuhn E, Carcangiu ML. Pitfalls in thyroid tumour pathology. *Histopathology* 2006;49:107-120.
  35. Kihara M, Yokomise H, Yamauchi A. Metastasis of renal cell carcinoma to the thyroid gland 19 years after nephrectomy: a case report. *Auris Nasus Larynx* 2004;31:95-100.